Patient_____

Ankle

TIBIA ------------------ x

MED. MALLEOLUS
TALUS ------
NAVICULAR
1ST CUNEIFORM
2ND CUNEIFORM
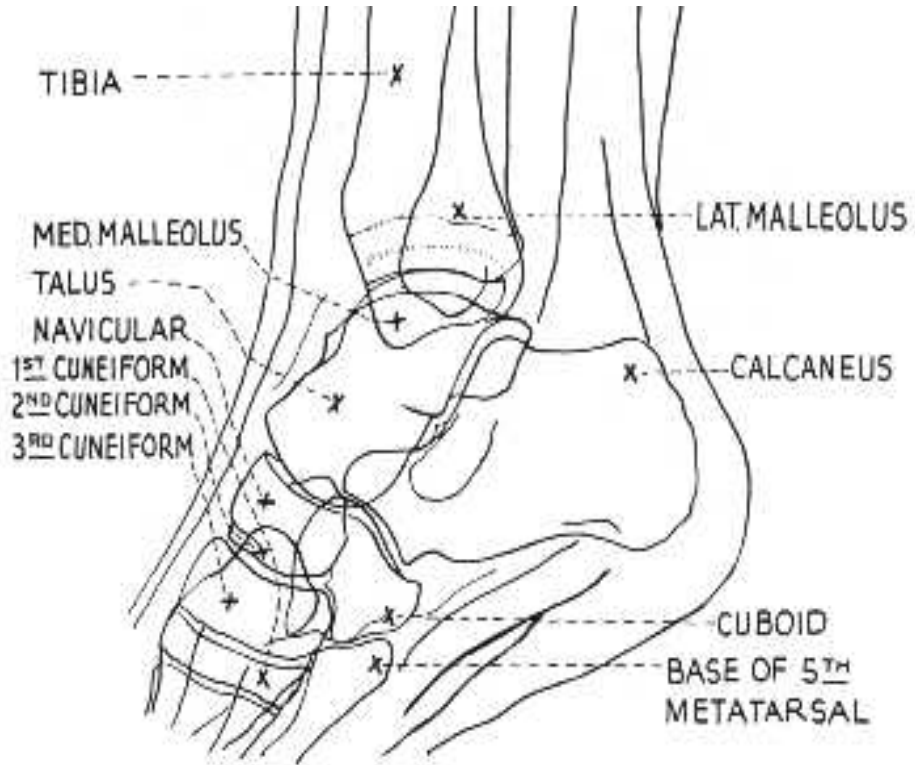3RD CUNEIFORM

LAT. MALLEOLUS

CALCANEUS

CUBOID
BASE OF 5TH
METATARSAL

This diagram was explained to me and I understand it.

Patient Signature _____Date_____

Witness _____ Date_____